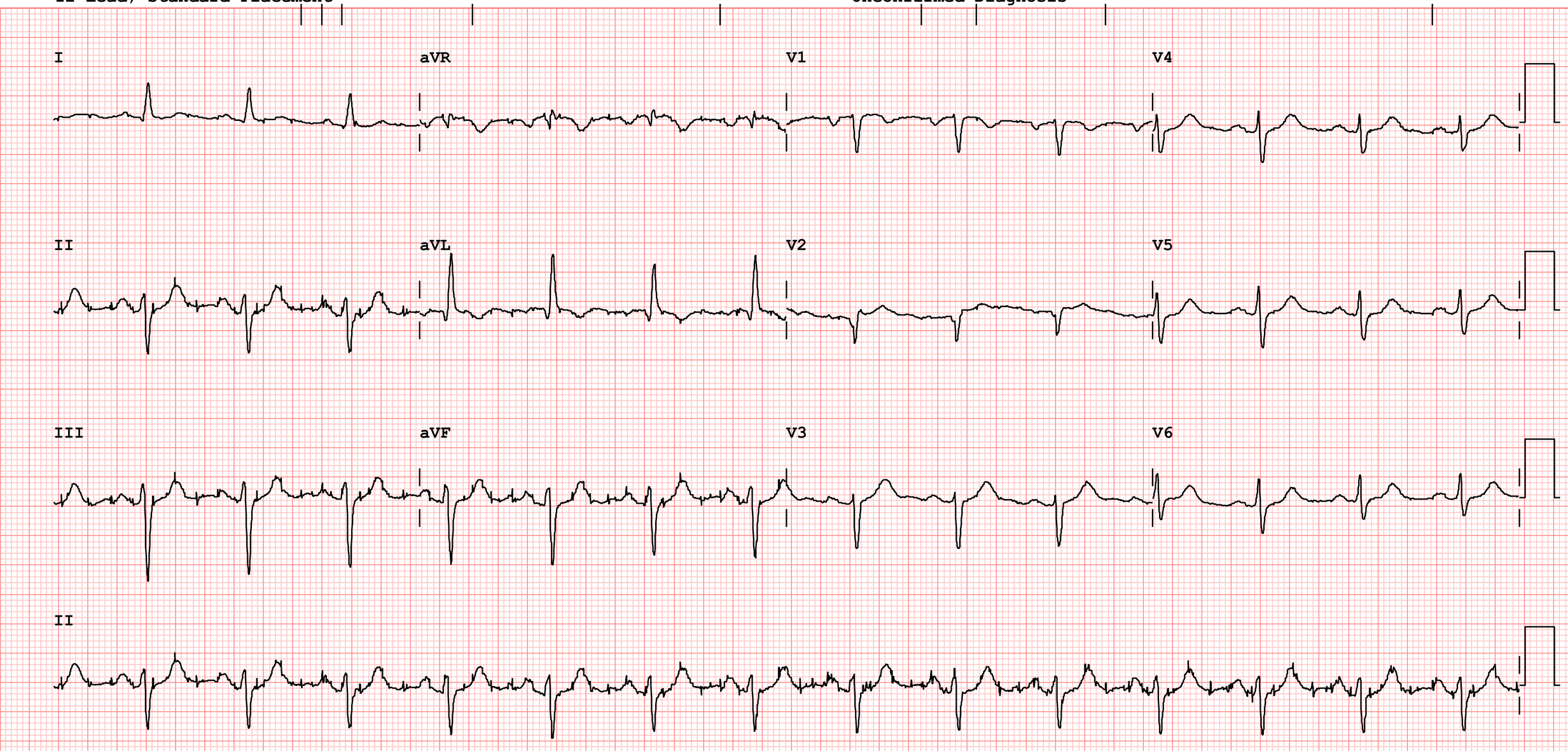
ILAPAKA ILAIAH 16/10/2020 11:16:20

60 Years Male SRINIVASA HEART CENTRE,HNK,WGL.

Rate	87	. ATRIAL-PACED COMPLEXES.....other complexes also detected
RR	690	. PROBABLE LEFT ATRIAL ENLARGEMENT.....P >50mS, <-0.10mV V1
PR	164	. LEFT ANTERIOR FASCICULAR BLOCK.....axis(240,-40), init forces inf
QRSD	93	. LOW VOLTAGE, PRECORDIAL LEADS.....precordial leads <1.0mV
QT	363	. ABNORMAL R-WAVE PROGRESSION, LATE TRANSITION.....QRS area<0 in V5/V6
QTcB	437	. BASELINE WANDER IN LEAD(S) V4
QTcF	411	
--AXIS--		
P	67	
QRS	-50	
T	80	

- ABNORMAL ECG -

12 Lead; Standard Placement Unconfirmed Diagnosis



Device: Speed: 25 mm/sec Limb: 10 mm/mV Chest: 10.0 mm/mV F 60~ 0.15-150 Hz 100B CL P?